NARABOINA NARSAMMA 18/07/2022 10:08:58

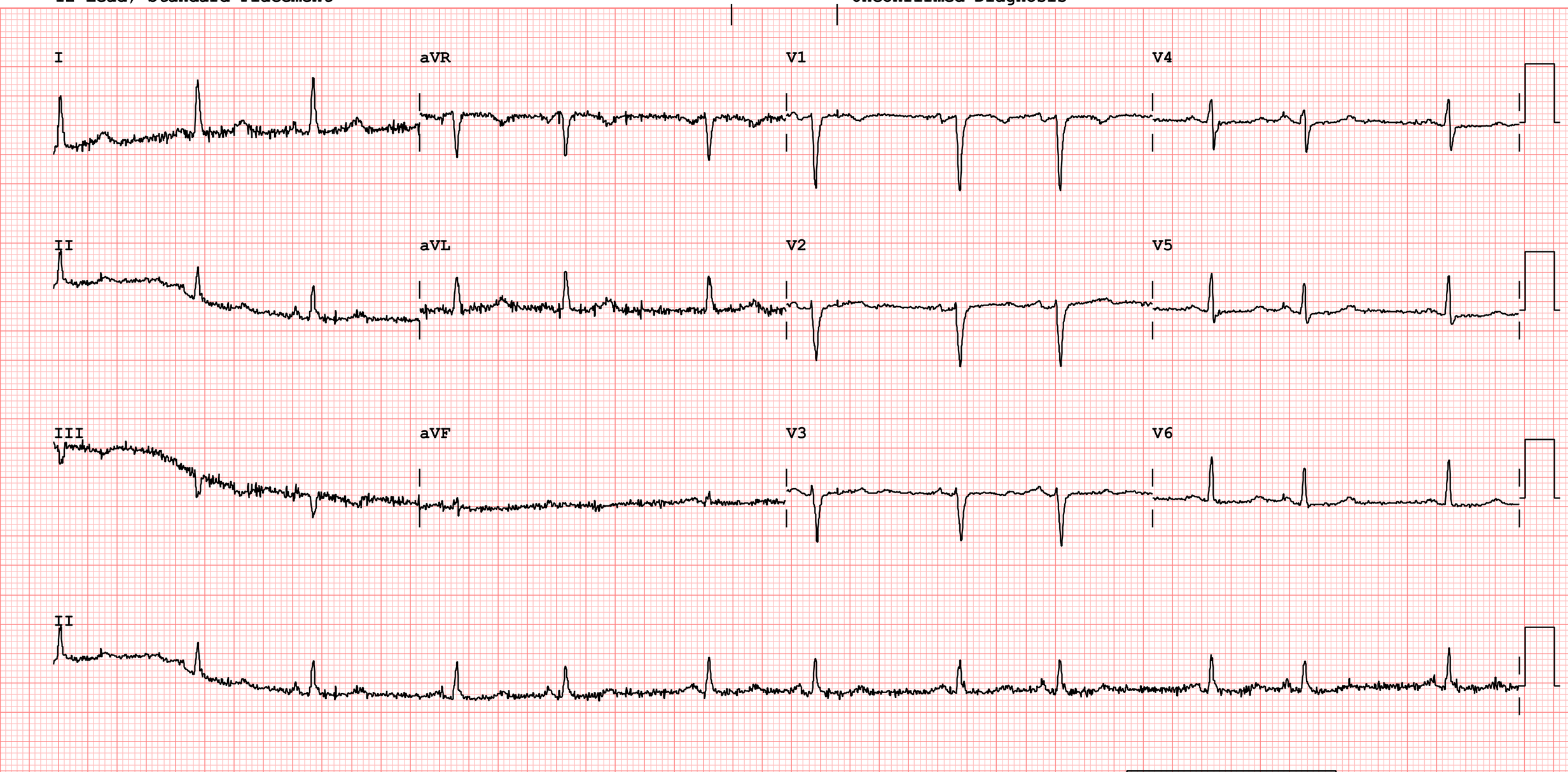
62 Years Female SRINIVASA HEART CENTRE,HNK,WGL.

Rate	63	. SINUS RHYTHM.....normal P axis, V-rate 50- 99
RR	952	. SUPRAVENTRICULAR BIGEMINY.....bigeminy string>4 w/ SV complexes
PR	145	. PROBABLE LEFT ATRIAL ENLARGEMENT.....P >50mS, <-0.10mV V1
QRSD	118	. NONSPECIFIC INTRAVENTRICULAR CONDUCTION DELAY.....QRSd >115mS, not LBBB/RBBB
QT	418	. BORDERLINE REPOLARIZATION ABNORMALITY.....ST dep & abnormal T
QTcB	428	. BASELINE WANDER IN LEAD(S) III,aVL
QTcF	425	
--AXIS--		
P	33	
QRS	3	
T	-23	

- ABNORMAL ECG -

12 Lead; Standard Placement

Unconfirmed Diagnosis



Device: Speed: 25 mm/sec Limb: 10 mm/mV Chest: 10.0 mm/mV F 60~ 0.15-150 Hz 100B CL P?